PATIENT CARE / EDUCATION / RESEARCH / COMMUNITY SERVICE

NEWS UPDATE FROM THE DEPARTMENT OF SURGERY UNIVERSITY HOSPITAL AND HEALTH SCIENCES CENTER AT STONY BROOK JULY 2006



Traditional operative management of thoracic aortic aneurysms involves extensive surgery requiring a large incision in the chest to place a synthetic graft to repair the diseased artery. This method can result in long hospital stays and painful recoveries. The revolutionary thoracic endoprosthesis means we now have a minimally invasive option for safely and effectively managing patients with aneurysms of the descending thoracic aorta.

John J. Ricotta, MD Professor and Chairman of Surgery & Chief of Vascular Surgery



## Performing Endovascular Thoracic Aortic Stent Grafting A Minimally Invasive Option For Repair of Aortic Aneurysms

Thoracic aortic aneurysm (TAA)—a bulge in the major artery from the heart—is a life-threatening condition that potentially may cause death as a result of rupture or dissection (tearing) and subsequent internal bleeding. The natural history of TAA is incompletely understood, but its prevalence is increasing as the population ages.

In fact, the incidence of TAA has increased more than three-fold in the past 40 years, partly because it is being identified more often than in the past by computed tomography (CT) of the chest, which is now more widely used to screen for other medical conditions. Most non-leaking TAAs are detected by tests such as chest x-ray or CT scan done for other reasons.

TAAs currently affect an estimated 31,000 individuals each year in the United States. However, they are generally believed to be significantly under-diagnosed because most people who have them experience no symptoms. Usually, no symptoms occur until the aneurysm begins to leak or expand.

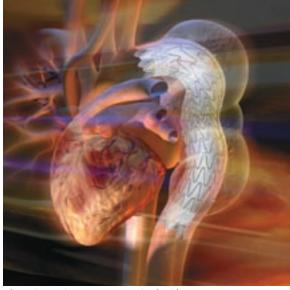

Thoracic aortic aneurysm repaired with endovascular stent bypass graft.

Our cardiovascular specialists cardiothoracic and vascular surgeons working together—are now performing the newly-developed minimally invasive endovascular stent grafting repair of TAAs. The entire operation is done within the aorta itself, via its branches in the groin, using the endovascular approach (*endo*-, within + *vascular*, vessel) with the aid of special technology and instrumentation.

Management of thoracic aortic disease can be complicated by the high morbidity (incidence of disease or medical conditions) associated with both medical and surgical

continued on Page 2

## Center for Treatment Of Aortic Disease Established

In an effort to take advantage of the new endovascular technology for treating the aorta, the Department has established the Center for Treatment of Aortic Disease that combines the expertise of our vascular and cardiothoracic surgeons.

Our aim is to provide comprehensive treatment for a wide range of aortic pathology, including acute aortic transection, aortic dissection, and thoracoabdominal aortic aneurysm.

This comprehensive treatment will comprise both traditional open surgery and the newer endovascular techniques.

Current efforts focus on the use of "hybrid" techniques that combine limited open operations with endovascular grafting to extend endoluminal repair to more complex anatomic situations.

#### **Endovascular Therapy Of** Thoracic Aneurysms

"Although many thoracic endografts are commercially available in Europe, only three such devices have been introduced to the United States. Gore TAG endoprosthesis was the first to enter clinical trials in the United States for treatment of descending thoracic aortic aneurysm, and gained the approval of the US Food and Drug Administration for general use in March 2005. Through clinical trials, the safety and efficacy of the Gore TAG endoprosthesis were proven and shown to be superior to those of open surgical repair."

Cho JS, Haider SE, Makaroun MS. Endovascular therapy of thoracic aneurysms: Gore TAG trial results. Semin Vasc Surg 2006;19:18-24.

## **Center for Treatment of Aortic Disease**

continued from Page 1

Our endovascular surgical team includes Drs. Allison J. McLarty and Thomas V. Bilfinger from cardiothoracic surgery and Drs. John J. Ricotta, Apostolos K. Tassiopoulos, and Antonios P. Gasparis from vascular surgery.

As part of ongoing efforts to manage aortic disease, our physicians follow many patients receiving conservative treatment for their moderate-sized aneurysms or stable type B dissections, and have established an aortic database to help trend outcome.

#### For consultations/appointments with our endovascular specialists, please call (631) 444-1820/-2565.

#### **POST-OP**

is published by the Department of Surgery University Hospital and Health Sciences Center Stony Brook, New York

<u>Editor-in-Chief</u> John J. Ricotta, MD

Writer/Editor Jonathan Cohen, PhD

Contributing Editor Andrew E. Toga, MBA, MPH

Advisory Board

Alexander B. Dagum, MD Martin S. Karpeh, Jr., MD Arnold E. Katz, MD Marci J. Shapiro, MD

All correspondence should be sent to: Dr. Jonathan Cohen Writer/Editor, POST-OP Department of Surgery Health Sciences Center T19 Stony Brook, NY 11794-8191

COVER IMAGE OF STENTED ANEURYSM COURTESY OF W. L. GORE & ASSOCIATES

DEPARTMENT OF SURGERY I UNIVERSITY HOSPITAL AND HEALTH SCIENCES CENTER I STONY BROOK UNIVERSITY

## **REPORT OF A CASE**

On May 12, our cardiovascular surgeons successfully placed an endovascular graft in the thoracic aneurysm of an elderly patient. Working closely together in the operating room, Allison J. McLarty, MD, assistant professor of surgery (cardiothoracic surgery) and head of thoracic aortic surgery, and John J. Ricotta, MD, professor and chairman of surgery, and chief of vascular surgery, performed the endovascular thoracic aortic stent grafting.

This case was the first endovascular repair of TAA performed at Stony Brook.

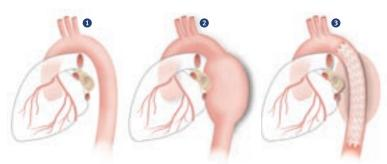

1) A normal heart. 2) Aneurysm (bulge) in descending thoracic aorta. 3) Repaired aorta with the endovascular stent bypass graft that seals off blood flow into aneurysm.

The patient was a 76-year-old woman, with hypertension and a history of stroke. Dr. McLarty and her colleagues had followed her aneurysm for two years, and it was growing in size. This active growth increased the risk of rupture or dissection. Preoperative CT scan showed the aneurysm had a diameter of 5.2 cm (2 inches).

Our surgeons opted to place an endovascular stent, because of the high risk of traditional open repair in this patient. The procedure took 2 hours. The patient received a 2-inch groin incision, instead of a thoracotomy (12- to 14-inch incision in the chest), and went home three days after the procedure, ambulatory and pain free.

"Endovascular stents are currently used by our vascular surgeons for treating abdominal aortic aneurysms, in lieu of open repair, and the technology is now available to be applied in the chest," explains Allison J. McLarty, MD, head of thoracic aortic surgery.

"This is a huge plus for the patient, given the significant morbidity and mortality, extended hospital stay, and lengthy recovery



Dr. Allison J. McLarty

that may be experienced by patients who have open repairs of their thoracic aortic aneurysms by thoracotomy. The endovascular technique is particularly valuable in the older, sicker patient."

A population-based study found that women with TAA were on average 76 years old at diagnosis, compared with men who were only 63 years old. Women were also found to have fewer surgical repairs, and the authors concluded that "advanced age may have influenced the decision for less operative intervention in the female cohort" (Clouse WD, Hallett JW Jr, Schaff HV, et al. Improved prognosis of thoracic aortic aneurysms: a population-based study. JAMA 1998;280:1926-9).

It is reasonable to infer that the number of TAA repairs performed in high-risk elderly patients will increase as a result of the new minimally invasive endovascular stenting operation, which now makes surgery a viable option for many of them.

> Endovascular route of delivery catheter (blue) for placement of stent, going from within femoral artery in upper groin, via small incision (circled in red), to thoracic aorta of heart. ILLUSTRATIONS BY KATHLEEN GEBHART MEDIA SERVICES | STONY BROOK UNIVERSITY

#### **Performing Endovascular Thoracic Aortic Stent Grafting** continued from Page 1

treatment. Given the complexity of performing open surgical repair of the thoracic aorta and its associated morbidities such as heart attack, stroke, paralysis, kidney damage, and prolonged ventilator support, new approaches to thoracic aneurysm repair are being investigated.

Because endovascular surgery involves a smaller incision, compared with that used in conventional operations, and also avoids the need for extracorporeal perfusion (use of heart-lung machine), it causes less disruption of the patient's physiology, or vital processes. Consequently, the hospital stay is usually much shorter and the patient's recovery much faster. Smaller scars are another major benefit.

Given that minimally invasive methods have been sought for decades, endovascular surgery—originally developed in the mid-1980s—is now a rapidly growing field of therapy. It may be used independently or in combination with conventional operations for treating cardiovascular disease.

At present, nearly every vascular bed in the body can be approached intraluminally (from within the vessels).

With the recent advent of the endograft, or "internal bypass" graft, the minimally invasive techniques of endovascular surgery can now be applied to treat aneurysmal as well as occlusive atherosclerotic disease—that is, to correct circulation problems in damaged or blocked arteries without having to resort to open surgery. TAA is one such problem.

## ABOUT THE STENT AND THE OPERATION

The stent device we currently use in the endovascular repair of TAAs is a flexible tube that resembles a child's finger-trap toy. It is composed of an expanded polytetrafluoroethylene (ePTFE; similar to Gore-Tex fabric) graft with an outer selfexpanding nitinol (nickel-titanium alloy) support structure to combine both device flexibility and material durability. It comes in a range of lengths and diameters.

The Food and Drug Administration, which approved the stent in March 2005 for descending TAAs, requires that surgeons have special training on how to use it. This stent, manufactured by W. L. Gore & Associates, is the first of its kind to gain FDA approval for use in TAA repair.

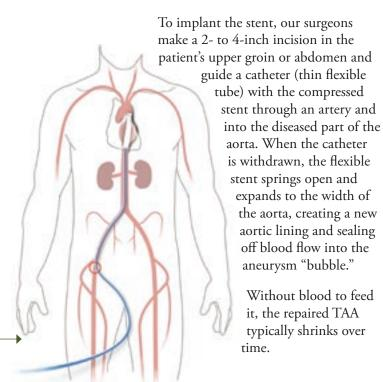

Precise placement is crucial: Once the stent is expanded, it cannot be readjusted. Our surgeons test on computer models before surgery to see what stent length and diameter will work best. In the operating room they guide the stent to the proper position by real-time x-ray images viewed on a monitor.

In clinical trials, use of the endovascular stent had fewer deaths than traditional surgical treatments, less blood loss, a shorter hospital stay, and quicker recovery. Unlike open surgery, the stent can be implanted under local anesthesia.

Endovascular thoracic aortic stent grafting is also an option for elderly patients and others who would be unable to withstand the traditional surgery, which involves making a 12- to 14inch-long opening in the chest and removing the diseased part of the aorta while the patient is kept alive on a heart-lung machine. As the stent has been used in trials only since 1999, it is unclear how long it will actually last. However, the device has held up so far in patients who have received it in the past several years.

## IN CONCLUSION

Traditional surgical repair of TAAs carries significant risks even in otherwise healthy individuals. Unfortunately, thoracic aortic disease is most prevalent in elderly patients with multiple comorbidities (coexisting medical conditions), making them poor surgical candidates.

This complex situation poses a considerable challenge for physicians caring for patients with progressing or acute TAAs since the surgical treatment may pose as much or more risk to their health than does the disease itself.

As a result of the morbidity associated with traditional surgical repair of TAAs, there is significant potential for the use of new technological advances, such as endovascular stent grafting, allowing for aneurysm repair with minimal invasiveness and decreased operative risk.

Thoracic endografting now provides the only alternative for many high-risk patients with TAAs who are denied conventional surgery because of known morbidity and mortality.

At Stony Brook University Hospital, as a further demonstration of our commitment to excellence in patient care, we currently perform endovascular thoracic aortic stent grafting, and plan to use it in the future, as well, for the treatment of aortic transections and complicated dissections.



Mrs. Frances Lesko, of Kings Park, NY, who underwent endovascular thoracic aortic stent grafting performed by Dr. Allison J. McLarty and Dr. John J. Ricotta (pictured here), at her follow-up visit three weeks post-op.

## **Thoracic Aortic Aneurysm in Profile**

- Definition: TAA is a life-threatening condition that causes considerable short- and long-term mortality due to rupture and dissection. Aneurysm is defined as dilatation (increase in size) of the aorta of greater than 150% of its normal diameter for a given segment. For the thoracic aorta, a diameter greater than 3.5 cm (1⅓ inches) is generally considered dilated, and greater than 4.5 cm (1⅔ inches) would be considered aneurysmal.
- **Location:** TAA occurs in the ascending aorta (25% of the time), the aortic arch (25% of the time), or the descending thoracic aorta (50% of the time). Note that aneurysms can develop anywhere along the aorta: 75% develop in the abdominal aorta that runs through the belly, and the rest develop in the thoracic aorta in the chest.
- **Causes:** The most common cause of TAA is atherosclerosis (hardening of the arteries). Other causes and/or risk factors include hypertension (high blood pressure); inherited connective tissue disorders, such as Marfan syndrome and Ehlers-Danlos syndrome; trauma, such as falls or motor vechicle accidents; smoking; previous dissection (tearing) of the aorta; and, rarely, infection that weakens a section of the aorta wall.
- **Incidence:** TAA is diagnosed at a rate of 10.4 in 100,000 people per year, though under-diagnosis due to absence of symptoms is common. Of note, the incidence of TAA has increased more than three-fold in the past 40 years, because of the increasing elderly population, as well as the increased use of CT scanning for other conditions in the chest.
- **Mortality/Morbidity:** The cumulative risk of TAA rupture is related to aneurysm diameter. In a recent series of 133 patients with TAA, risk of rupture at five years was 0% for diameter less than 4 cm (1½ inches), 16% for diameter 4-5.9 cm (1½ to 2¼ inches), and 31% for aneurysms greater than 6 cm (2½ inches) in diameter. Overall survival for TAA has improved significantly in the past 15 years.
- Race: TAA is most common among whites.
- **Gender:** TAA affects men and women at about the same rate. Women are significantly older at their initial diagnosis than men, and rupture occurs more frequently in women.
- Age: The average age of patients at diagnosis of TAA is 60-70 years, while the incidence of TAA increases dramatically with age.
- **Symptoms:** Only 25% of individuals with TAA have symptoms, which result from the pressure of the enlarging aorta against nearby structures and thus depend on the aneurysm's location. Typical symptoms are pain (usually high in the back), coughing, and wheezing. Rarely, a person coughs up blood. Difficulty in swallowing or hoarseness may occur.

Ruptured TAA causes excruciating pain that usually begins high in the back. This pain may radiate down the back and into the abdomen as the rupture progresses. The pain may also be felt in the chest and arms, as it is during a heart attack. *Emergency surgery is needed for survival.* 

**Treatment:** For TAA that is 6 cm (2½ inches) wide or larger, surgical repair using a synthetic bypass graft is usually performed. Surgery is also indicated for smaller aneurysms that are actively growing larger, or in patients with connective tissue disorders. Risk of death is about 5-15% during the repair (generally less when endovascular versus traditional open surgery), but is about 50% during an operation for a ruptured aneurysm. Untreated ruptured TAA is always fatal. Five-year survival for patients with unrepaired TAA greater than 6 cm is 20-25%.

## SPECIAL EDITION SPECIAL EDITION SPECIAL EDITION SPECI



Please visit the **Department of Surgery** website at **www.uhmc.sunysb.edu/surgery** 



www.stonybrookphysicians.com

# Stony Brook Surgical Associates, PC

#### BREAST CARE (631) 444-4550 (tel) (631) 444-6348 (fax)

John S. Brebbia, MD Martyn W. Burk, MD, PhD Martin S. Karpeh, Jr., MD Louis T. Merriam, MD Brian J. O'Hea, MD Colette R.J. Pameijer, MD

## BURN CARE

(631) 444-2565 (tel) (631) 444-6176 (fax) John S. Brebbia, MD Marc J. Shapiro, MD

#### CARDIOTHORACIC SURGERY (631) 444-1820 (tel) (631) 444-8963 (fax)

Thomas V. Bilfinger, MD, ScD Irvin B. Krukenkamp, MD Allison J. McLarty, MD Todd K. Rosengart, MD Frank C. Seifert, MD

#### COLON AND RECTAL SURGERY (631) 444-2565 (tel) (631) 444-6348 (fax) Marvin L. Corman, MD

#### (631) 444-4545 (tel) (631) 444-6348 (fax) David E. Rivadeneira, MD William B. Smithy, MD

#### GENERAL/GASTROINTESTINAL SURGERY

(631) 444-4545 (tel) (631) 444-6176 (fax)

John S. Brebbia, MD Louis T. Merriam, MD Michael F. Paccione, MD, DDS James A. Vosswinkel, MD Kevin T. Watkins, MD

#### (631) 444-2565 (tel) (631) 444-6176 (fax)

Marc J. Shapiro, MD

#### OTOLARYNGOLOGY (ENT)-HEAD AND NECK SURGERY (631) 444-4121 (tel)

(631) 444-4189 (fax)

Prajoy P. Kadkade, MD Arnold E. Katz, MD Denise C. Monte, MD Kepal N. Patel, MD Ghassan J. Samara, MD Maisie L. Shindo, MD

#### PEDIATRIC SURGERY (631) 444-4545 (tel) (631) 444-8824 (fax)

Thomas K. Lee, MD Cedric J. Priebe, Jr., MD Richard J. Scriven, MD

#### PLASTIC AND RECONSTRUCTIVE SURGERY (631) 444-4666 (tel)

(631) 444-6007 (fax) Balvant P. Arora, MD Duc T. Bui, MD Alexander B. Dagum, MD Steven M. Katz. MD

#### **PODIATRIC SURGERY**

(631) 444-4545 (tel) (631) 444-4539 (fax) Valerie A. Brunetti, DPM

#### SURGICAL ONCOLOGY (631) 444-2565 (tel)

(631) 444-6348 (fax) Marvin L. Corman, MD Martin S. Karpeh, Jr., MD Colette R.J. Pameijer, MD

## (631) 444-4545 (tel)

(631) 444-6348 (fax) Martyn W. Burk, MD, PhD Brian J. O'Hea, MD Kepal N. Patel, MD David E. Rivadeneira, MD William B. Smithy, MD

#### TRANSPLANTATION

(631) 444-2209 (tel) (631) 444-3831 (fax) John J. Ricotta, MD Wayne C. Waltzer, MD

The State University of New York at Stony Brook is an equal opportunity/ affirmative action educator and employer. This publication can be made available in an alternative format upon request.

#### TRAUMA/SURGICAL CRITICAL CARE (631) 444-2565 (tel)

(631) 444-6176 (fax) John S. Brebbia, MD

Louis T. Merriam, MD Michael F. Paccione, MD, DDS Marc J. Shapiro, MD James A. Vosswinkel, MD

#### VASCULAR SURGERY (631) 444-2565 (tel)

(631) 444-8824 (fax) Cheng H. Lo, MD John J. Ricotta, MD Apostolos K. Tassiopoulos, MD

(631) 444-4545 (tel) (631) 444-8824 (fax) Antonios P. Gasparis, MD

#### **OFFICE LOCATIONS**

University Hospital Level 5, Suite 5 Nicolls Road Stony Brook, NY 11794 (631) 444-2565 (tel) (631) 444-8973 (fax)

Surgical Care Center & Breast Care Center 37 Research Way East Setauket, NY 11733 (631) 444-4545/-4550 (tel) (631) 444-4539/-6348 (fax)

Plastic and Cosmetic Surgery Center 24 Research Way, Suite 100 East Setauket, NY 11733 (631) 444-4666 (tel) (631) 444-4539 (fax)

DEPARTMENT OF SURGERY UNIVERSITY HOSPITAL AND HEALTH SCIENCES CENTER STONY BROOK UNIVERSITY Stony Brook, NY 11794-8191

#### Nonprofit Organization U.S. Postage PAID

Stony Brook University Permit #65